Appareil génital externe de la femme



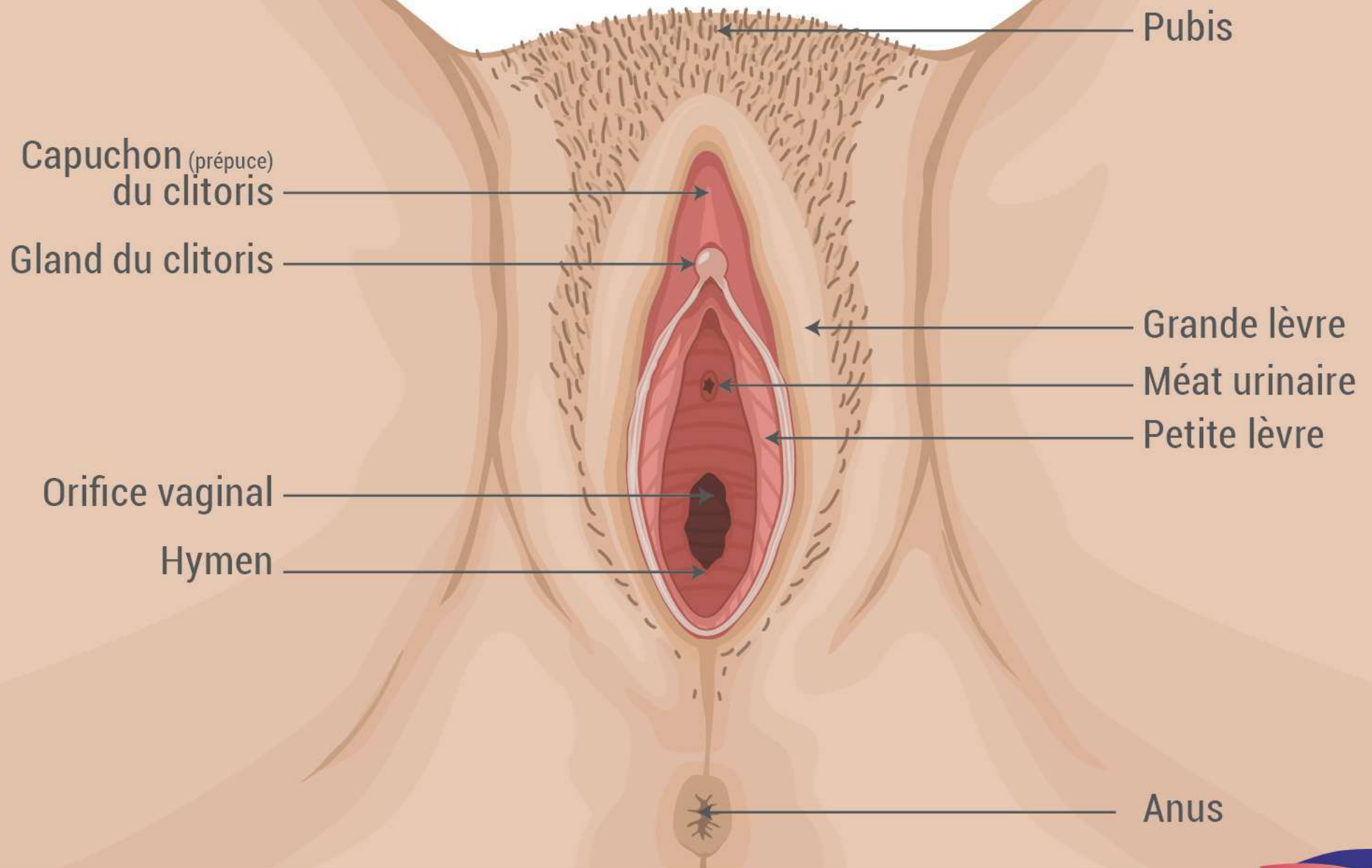

Appareil génital interne de la femme



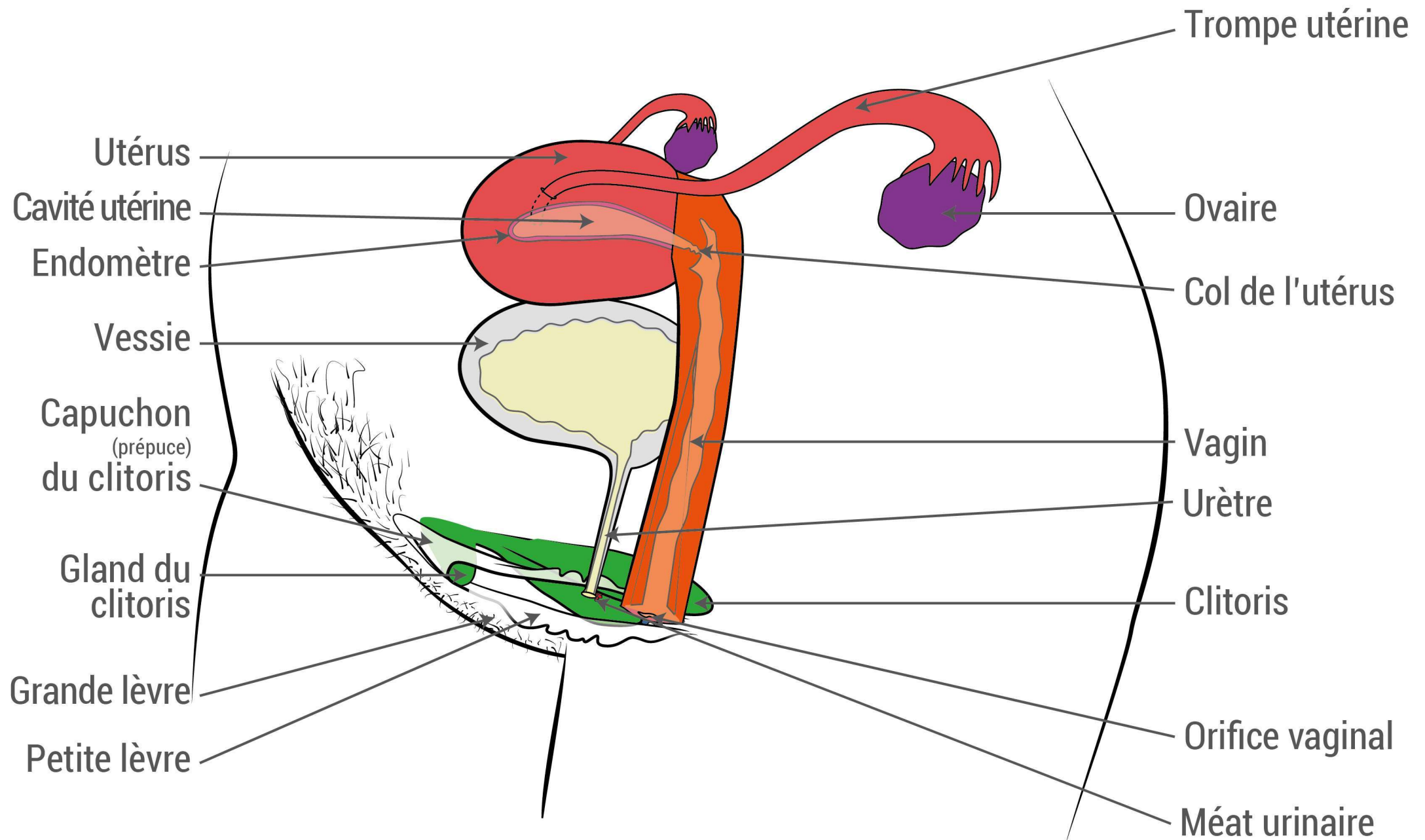

Appareil génital externe de l'homme

Méat
urinaire

Gland

Prépuce

Pubis

Verge

Scrotum



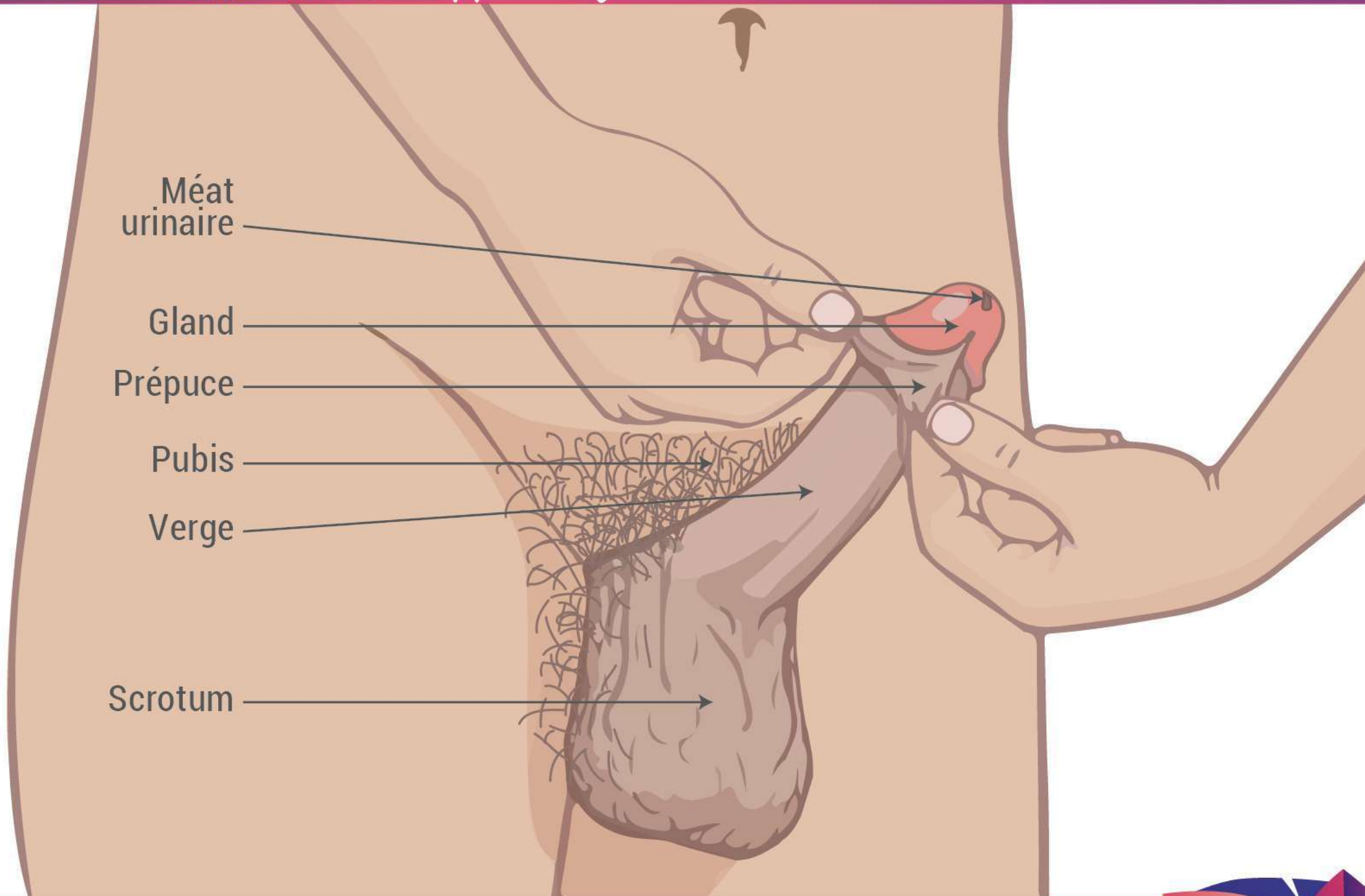

Appareil génital interne de l'homme

